

FIG. 1

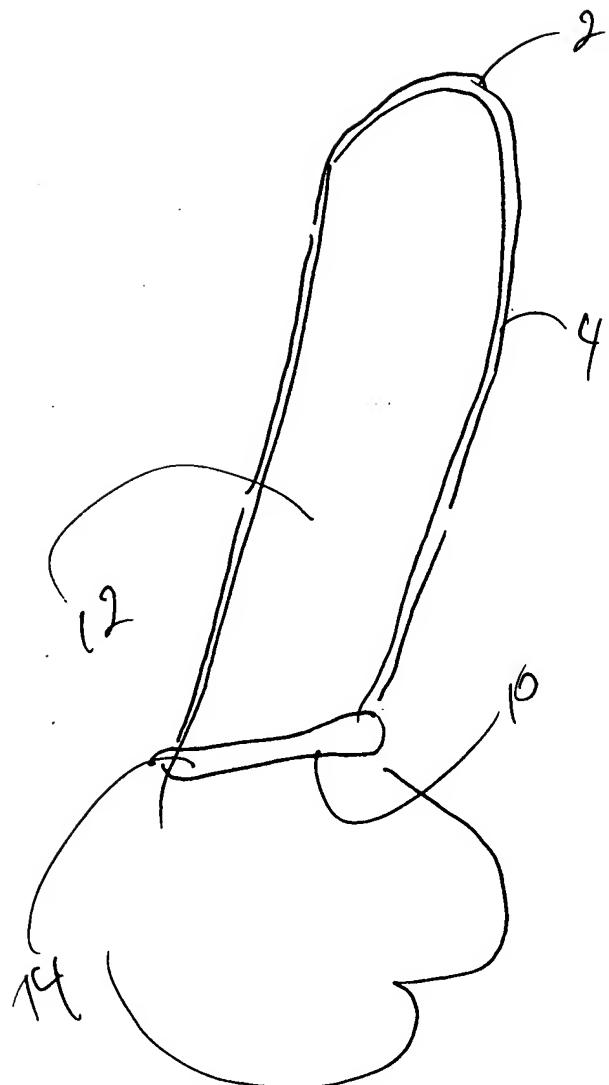

FIG. 2

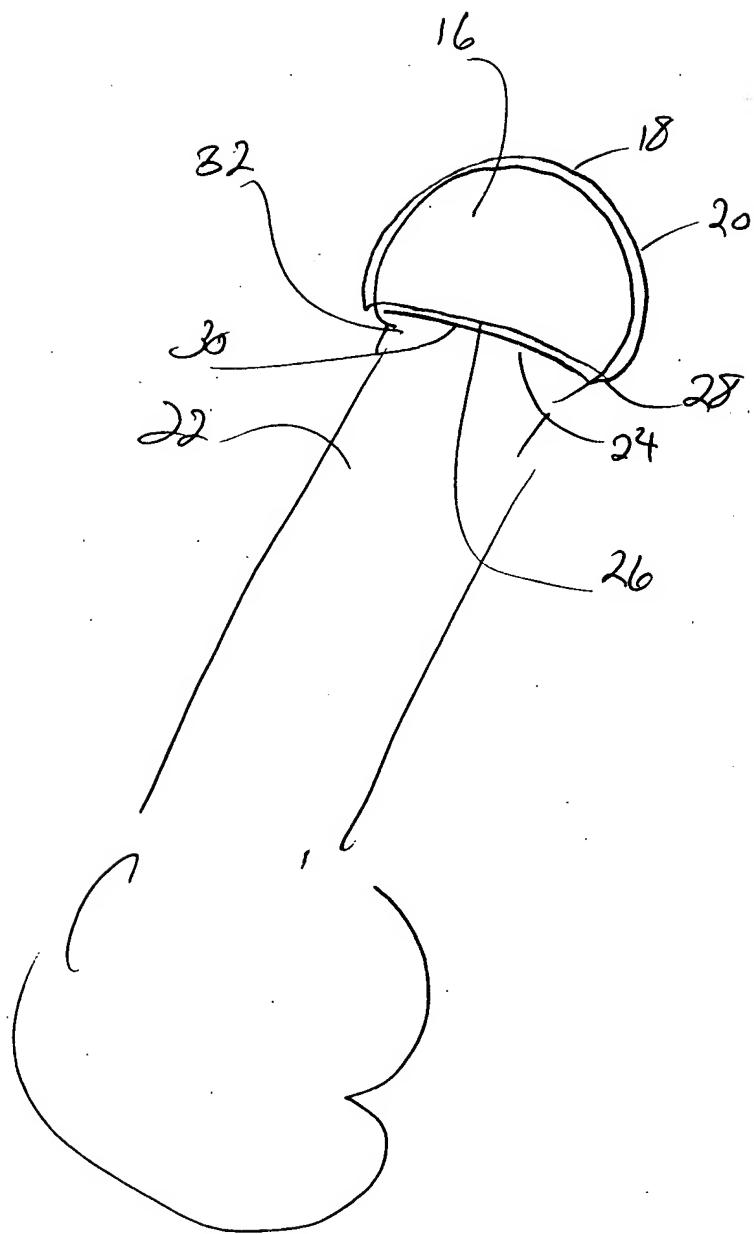

Fig. 3



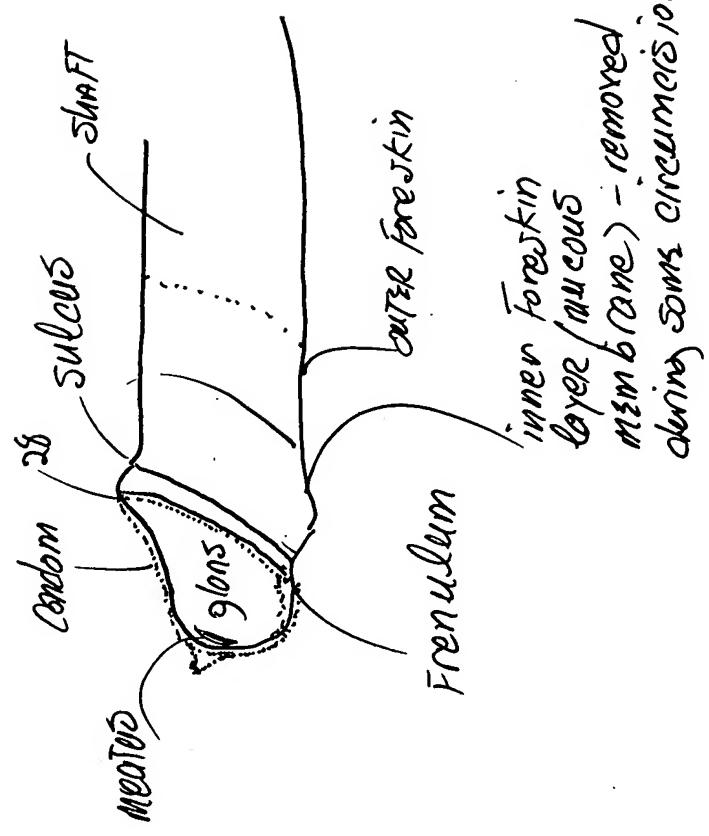

inner foreskin
layer (mucous
membrane) - removed
during some circumcisions

Fig. 4

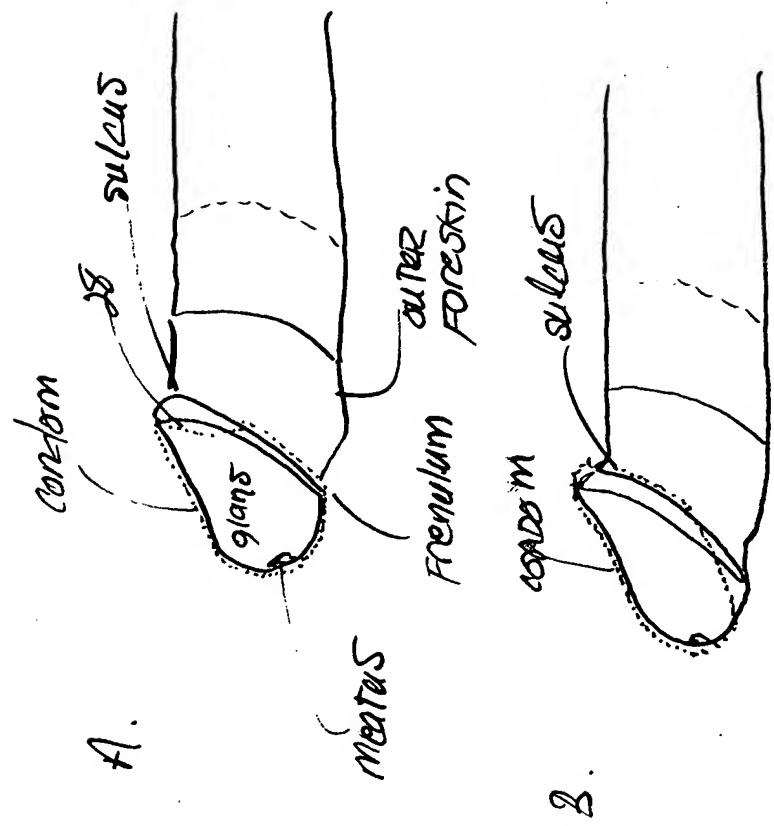

FIG. 5

A.



B.

